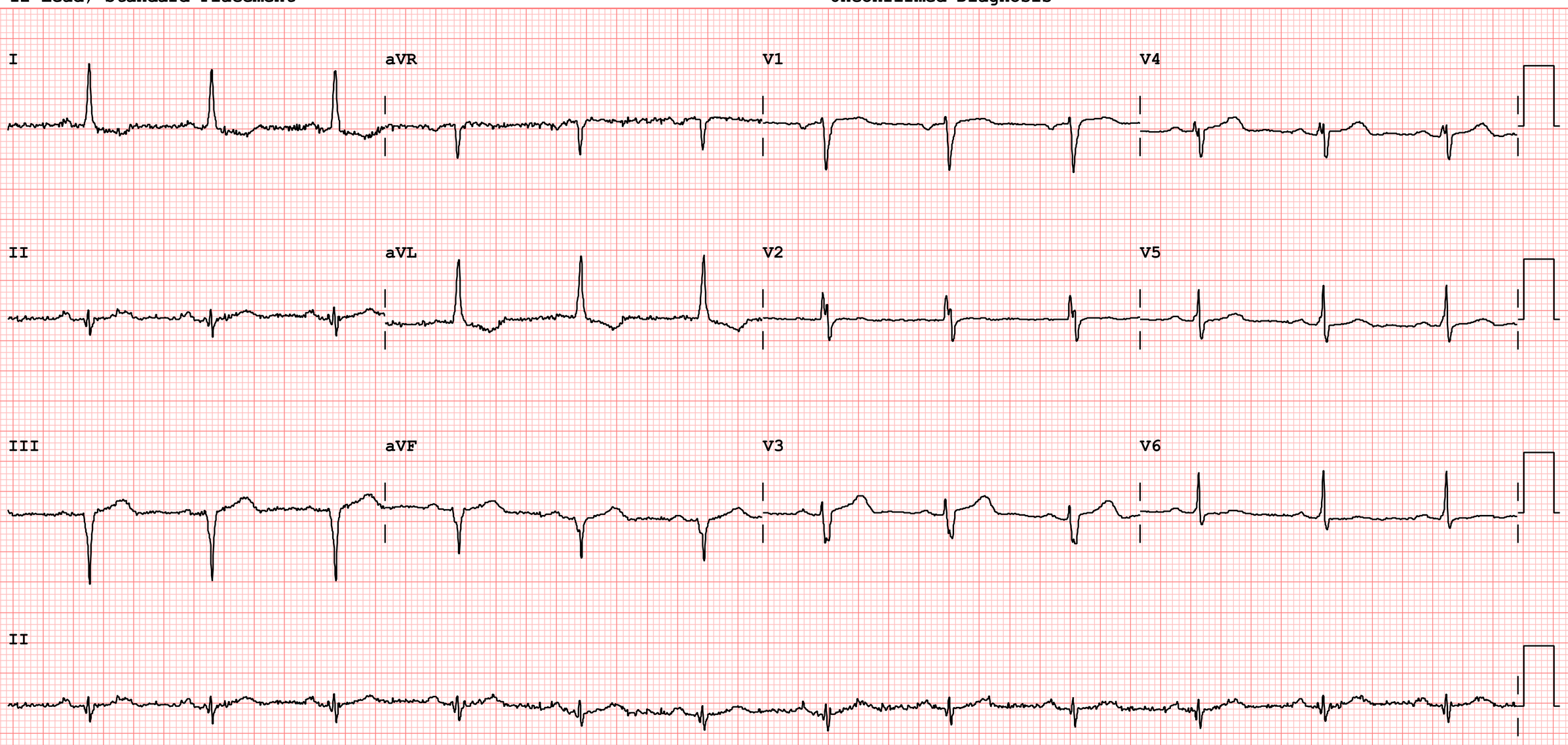
MOTAPOTHULA UPPALAIAH 26/07/2022 10:06:31

58 Years Male SRINIVASA HEART CENTRE,HNK,WGL.

Rate	73	. SINUS RHYTHM.....normal P axis, V-rate 50- 99
RR	822	. ABNORMAL R-WAVE PROGRESSION, EARLY TRANSITION.....QRS area>0 in V2
PR	168	. INFERIOR INFARCT, OLD.....Q >35mS, II III aVF
QRSD	93	. LATERAL LEADS ARE ALSO INVOLVED.....lat Q or ST-T abnormalities
QT	367	. BASELINE WANDER IN LEAD(S) V4
QTcB	405	
QTcF	392	
--AXIS--		
P	19	
QRS	-36	
T	117	

- ABNORMAL ECG -

12 Lead; Standard Placement Unconfirmed Diagnosis



Device: Speed: 25 mm/sec Limb: 10 mm/mV Chest: 10.0 mm/mV F 60~ 0.15-150 Hz 100B CL P?